

Concurrent Infection of the Central Nervous System by *Borrelia burgdorferi* and *Bartonella henselae*

Evidence for a Novel Tick-borne Disease Complex

Eugene Eskow, MD; Raja-Vemkitesh S. Rao, PhD; Eli Mordechai, PhD

Objectives: To investigate *Bartonella henselae* as a potential human tick-borne pathogen and to evaluate its role as a coinfecting agent of the central nervous system in the presence of neuroborreliosis.

Design: Case report study.

Setting: A primary health care center in Flemington, NJ, and the Department of Research and Development at Medical Diagnostic Laboratories LLC in Mt Laurel, NJ.

Subjects: Two male patients (aged 14 and 36 years) and 2 female patients (aged 15 and 30 years, respectively) with a history of tick bites and Lyme disease.

Main Outcome Measures: Laboratory and diagnostic findings before and after antimicrobial therapy.

Results: Patients residing in a Lyme-endemic area of New Jersey with ongoing symptoms attributed to chronic Lyme

disease were evaluated for possible coinfection with *Bartonella* species. Elevated levels of *B henselae*-specific antibodies were found in these patients using the immunofluorescent assay. *Bartonella henselae*-specific DNA was detected in their blood. None of these patients exhibited the clinical characteristics of cat-scratch disease. Findings of cerebrospinal fluid analysis revealed the presence of both *B henselae*- and *Borrelia burgdorferi*-specific DNA. *Bartonella henselae*-specific DNA was also detected in live deer ticks obtained from the households of 2 of these patients.

Conclusions: Our data implicate *B henselae* as a potential human tick-borne pathogen. Patients with a history of neuroborreliosis who have incomplete resolution of symptoms should be evaluated for *B henselae* infection.

Arch Neurol. 2001;58:1357-1363

From Hunterdon Medical Center (Dr Eskow) and the Vector-Borne Disease Research Institute LLC (Drs Eskow and Mordechai), Flemington, NJ, and the Medical Diagnostic Laboratories LLC, Mt Laurel, NJ (Drs Rao and Mordechai).

LYME DISEASE is a tick-borne spirochetal disease caused by *Borrelia burgdorferi* and first recognized in this country in 1975 among children with acute arthritis in southeastern Connecticut. It is now the most commonly reported tick-borne illness in the United States. There are myriad potential neurologic manifestations, including aseptic meningitis, encephalitis, demyelinating encephalopathy, chorea, ataxia, seizures, cranial nerve palsies, myelitis, Guillain-Barré syndrome, mononeuritis multiplex, and benign intracranial hypertension.¹ Mild chronic encephalopathy may be the most common neurologic symptom in patients with late-stage Lyme disease. The symptoms tend to be diffuse and nonspecific, and patients typically report memory loss, sleep disturbance, fatigue, and depression.² The chronicity of these symptoms, despite parenteral antibiotic therapy, is well known to clinicians with

experience in neuroborreliosis treatment.³ The cause of these persistent neurologic symptoms continues to be elusive.

Infections with *Bartonella* species have been reported in both immunocompromised and immunocompetent hosts. A wide spectrum of disease has been

For editorial comment see page 1345

described in immunocompetent individuals, including bacillary angiomatosis, peliosis hepatis, lymphadenitis, and aseptic meningitis with bacteremia and cat-scratch disease.⁴ *Bartonella* species are vector-transmitted, blood-borne, intracellular, gram-negative bacteria that can induce prolonged infection in the host. Persistent infections in domestic and wild animals result in a substantial reservoir of *Bartonella* organisms in nature that can serve as a source for inadvertent human infection.⁵ The prevalence of bacteremia

METHODS

BLOOD SAMPLES AND ISOLATION OF PERIPHERAL BLOOD LYMPHOCYTES

Venous blood (10 mL) was obtained by venipuncture and collected in a yellow-top tube (ACD solution A; Becton Dickinson, Franklin Lakes, NJ). Peripheral blood lymphocytes were isolated by the Ficoll-Hypaque gradient centrifugation of the blood (Sigma Chemical, St Louis, Mo) at 1600 rpm for 30 minutes, in a Centra CL2 labtop centrifuge (Fisher Scientific, Pittsburgh, Pa). The lymphocyte ring was isolated and rinsed twice with phosphate-buffered saline, and cells were stained with trypan blue to determine cellular viability.

LYME DISEASE SEROLOGIC EVALUATION

Serum samples were obtained from all 4 individuals and assayed by Western blot analysis for *B burgdorferi* IgG and IgM using the commercially available Marblot strip test system (MarDx Diagnostics, Carlsbad, Calif). The interpretation of *B burgdorferi* Western blot results satisfied the surveillance case definition of *B burgdorferi* infection of the Centers for Disease Control and Prevention.

DNA EXTRACTION

The lymphocytes were dissolved in 470 μ L of tris-EDTA buffer (10 mM tris-hydrochloride [pH, 8.0] and 1 mM EDTA), 25 μ L of 10% sodium dodecyl sulfate, and 12 μ L of freshly prepared deoxyonuclease-free proteinase K (10 mg/mL). The mixture was incubated at 55°C for 2 hours; DNA was extracted by phenolchloroform extraction and ethanol precipitation. The purified DNA was dissolved in pyrogen-free, double-distilled water, and quantified using a Genesys-5 spectrophotometer (Spectronic Instruments, Rochester, NY). The purified, quantitated DNA was used as a template for *Bartonella henselae* and *B burgdorferi* PCR analysis. Nucleic acid was extracted for *Ehrlichia* PCR testing by the DNAzol method (Invitrogen; Molecular Research Center Inc, Grand Island, NY), as described by the manufacturer. The DNA extraction process for *B microti* from human blood specimens was described by Persing et al.¹⁰ Briefly, whole blood (1 mL) was treated with TE, hypotonic lysis solution (10 mM tris [pH, 7.4] and 1 mM EDTA) and then centrifuged (at room temperature, 16000g, for 5 minutes). The pellet was washed 3 times with TE, taking care to remove the erythrocyte ghost layer after each wash. To the pellet was added 200 μ L of buffer K (50 mM tris [pH, 8.3], 1.5 mM magnesium chloride, 0.45% nonidet P-40, 0.45% Tween 20, and 10 μ g of proteinase K per milliliter). The pellet was dispersed by vortexing and incubated at 55°C for 1 hour, at 95°C for 10 minutes to inactivate the protease and denature the genomic target DNA, and then cooled immediately on ice. The purified, quantitated DNA was used as a template for *B microti* PCR analysis.

PRIMERS

The PCR primers for the identification of *B henselae*,¹¹ *B burgdorferi*,¹² *B microti*,¹⁰ and *Ehrlichia*¹³ have been described. The sensitivity and specificity of the *B burgdorferi* primers are well described.¹⁴ No statistically significant differences between chromosomal gene primer pairs and plasmid primer pairs were seen in CSF and skin specimens.¹⁴ The primers

were synthesized by Research Genetics (Huntsville, Ala) and purified by high-performance liquid chromatography. Their sequences are given in **Table 1**.

POLYMERASE CHAIN REACTION

The PCR mixtures (50 μ L) contained extracted DNA (5 μ L, 0.2 μ g/ μ L), P24E and P12B primers (50 nM), 10 mM tris-hydrochloride (pH, 8.3), 50 mM potassium chloride, 3 mM magnesium chloride, 0.001% (wt/vol) gelatin, the nucleotides dATP, dCTP, dGTP, and dTTP (each at a concentration of 200 mmol/L), and 2.5 U of Taq DNA polymerase (Perkin-Elmer, Foster City, Calif). The PCR was carried out in 0.2-mL tubes. The thermocycler was a Perkin-Elmer GeneAMP PCR system 2400. The PCR program ran for 3 minutes at 94°C, followed by 40 one-minute cycles at 94°C, 1 minute at 56°C, and 1.5 minutes at 72°C. The program finished with an additional 10-minute extension step at 72°C. A 30- μ L sample of the final reaction product was run on 1% agarose gel containing 0.5 μ g of ethidium bromide per milliliter, and the gel was photographed under UV light. For optimization of the PCR conditions for clinical specimens, normal blood was artificially spiked with in vitro-cultivated *B henselae*. A controlled number of *B henselae* (American Type Culture Collection 49882, ATCC, Rockville, Md), ranging from 10 to 10⁵ pathogens was added to 5 mL of whole blood. These spiked samples were treated as described above. The PCR analysis of *B burgdorferi*, *B microti*, and *Ehrlichia* was carried out as described.^{10,12,13}

HISTONE PCR

Aliquots (5 μ L) of the newly extracted DNA were mixed in a 50- μ L PCR reaction mixture containing 10 \times PCR buffer (Perkin Elmer), 3 mM magnesium chloride, 200 mM dNTP, 2.5 μ L of Taq DNA polymerase (5 U/ μ L), and 1 μ L (8 pmol) of 5'- and 3'-histone amplifier primer set. The histone primers are complementary to the DNA of a constitutively expressed human histone gene *H3.3* as described.¹⁵ The amplification process was subjected to 30 cycles of PCR (each cycle at 94°C for 45 seconds, 60°C for 45 seconds, and 72°C for 90 seconds) in a 2400 Perkin-Elmer DNA thermocycler. The histone primers served as internal controls for the sample's DNA integrity, presence of inhibitors, and intersample equivalency of total amount of DNA analyzed.

PRECAUTIONS AGAINST CONTAMINATION

The extraction of DNA and PCR were performed under sterile conditions and in separate rooms. In addition, all positive samples were confirmed by reextraction from the original sample, followed by amplification in triplicate. *Bartonella henselae* DNA-positive status was defined as samples that were positive initially, and in at least 1 of the replicates after reextraction. Pyrogen-free water was used in the isolation of DNA from the blood specimen. The Eppendorff microcentrifuge tubes and the PCR tubes were sterilized in an autoclave and UV irradiated. New Finn pipettes were used solely with the filter tips for PCR. Disposable plastic trays were used to prepare PCRs in a UV-irradiated PCR biohood. Blood and CSF samples (n=10: 5 of CSF and 5 of blood) from individuals with no evidence of tick-borne disease were used in the PCR assays as negative controls. In addition, the patients in this study were the first in our laboratory to test positive for *B henselae*.

Table 1. Sequences and Positions of Oligonucleotide Primers Used for *Bartonella henselae* Polymerase Chain Reaction Amplification

Oligo Name	Oligo Sequence	Target Gene	Equivalent Nucleotide	Position
P24E	GGA ATT CCC TCC TTC AGT TAG GCT GG	16S rRNA <i>Bartonella henselae</i>	964-990	→
P12B	CGG GAT CCC GAG ATG GCT TTT GGA GAT TA		1243-1214	←
LY1	GAA ATG GCT AAA GTA AGC GGA ATT GTA C	Ly-1 chromosomal <i>Borrelia burgdorferi</i>	16-42	→
LY2	CAG AAA TTC TGT AAA CTA ATC CCA CC		222-247	←
Bab1	CTT AGT ATA AGC TTT TAT ACA GC	ss-rDNA <i>Babesia microti</i>	39-53	→
Bab4	ATA GGT CAG AAA CTT GAA TGA TAC A		251-275	←
HGE1F	GGA TTA TTC TTT ATA GCT TGC T	16S rDNA <i>Ehrlichia</i>	52-73	→
HGE3R	TTC CGT TAA GAA GGA TCT AAT CTC		948-971	←
HME1F	CAA TTG CTT ATA ACC TTT TGG T		52-73	→
HME3R	CCC TAT TAG GAG GGA TAC GAC CTT		948-971	←

*Oligo indicates oligonucleotide primer; rRNA, ribosomal RNA; and rDNA, ribosomal DNA. Arrows indicate the direction of the primer.

can range from 50% to 95% in select rodent, cat, deer, and cattle populations.⁵

It has been speculated that ongoing symptoms in chronic Lyme disease may be caused by a second tick-borne pathogen.⁶ A recent study from the Netherlands found a surprisingly high percentage of *Ixodes ricinus* ticks infected by *Bartonella* species.⁷ *Bartonella*-specific DNA has also been amplified from *I ricinus* ticks in Poland.⁸ A novel *Bartonella* species has been found in the blood of wild mice (*Peromyscus leucopus*) exclusively in conjunction with *B burgdorferi* and *Babesia microti*.⁹ These findings have generated interest in the role of *Bartonella* species as a possible human tick-borne pathogen.

Our study was based on clinical and laboratory data obtained from patients with chronic Lyme disease residing in central New Jersey. These patients exhibited a variety of ongoing symptoms despite previous courses of antibiotic therapy. One of the coinvestigators, who was unaware of the clinical status of the study subjects, conducted polymerase chain reaction (PCR) analyses of cerebrospinal fluid (CSF) for both *B burgdorferi* and *Bartonella* species. Polymerase chain reaction amplifications were also performed on *Ixodes scapularis* ticks obtained from the households of 2 of these patients. The clinical course of these patients is described.

RESULTS

CASE 1

Our first patient was a previously healthy 14-year-old male adolescent who developed gradually worsening frontal headaches, fatigue, and knee arthralgia. These symptoms were accompanied by low-grade fever, insomnia, and the inability to concentrate in school. He revealed that 3 months prior to the onset of illness, a small tick was removed from his scalp. However, he did not seek medical attention at that time.

Results of initial testing for Lyme disease and babesiosis were negative. There was no improvement in his symptoms following a trial of therapy with doxycycline hyclate (200 mg/d for 6 weeks). The patient was unable

to attend school owing to severe fatigue, headaches, and cognitive dysfunction. He was previously an excellent student with rare absences from school. Computed tomographic scans of the brain revealed no distinct abnormality.

Results of further testing revealed *B henselae* in the blood (IgG titer, 1:64 using the immunofluorescence assay [IFA]). *Bartonella henselae*-specific DNA was successfully amplified from his blood and CSF (atraumatic spinal tap). Interestingly, results of PCR analysis of this same CSF specimen were positive for *B burgdorferi*-specific DNA. It should be noted that the patient denied exposure to cats in the months preceding his illness. He was treated with a 6-week course of cefotaxime sodium (6 g/d) and experienced a prompt resolution of his symptoms.

During his therapy, a live deer tick (*I scapularis*) was found in his household. Findings of PCR analysis of this tick were positive for both *B henselae*- and *B burgdorferi*-specific DNA.

CASE 2

A 36-year-old man presented with a history of late-stage Lyme disease. He remained symptomatic despite receiving an 8-week course of intravenous ceftriaxone sodium (2 g/d). Specifically, he continued to report frontal headaches, fatigue, recent memory loss, depression, and arthralgia. He also reported episodes of confusion and a markedly shortened attention span. He was disabled from his job as a truck driver for a period of several months. Magnetic resonance images of his brain revealed no distinct abnormality. He exhibited positive *B henselae* serologic test results (IgG ratio, 1:128 using IFA). *Bartonella henselae*-specific DNA was successfully amplified from his blood. Lumbar puncture was performed, and PCR findings revealed the presence of both *B henselae*- and *B burgdorferi*-specific DNA in the same CSF sample. Therapy was initiated with intravenous cefotaxime sodium (8 g/d for 28 days). He became more lucid, and his ability to concentrate improved. He also reported improvement in his recent memory and resolution of headache.

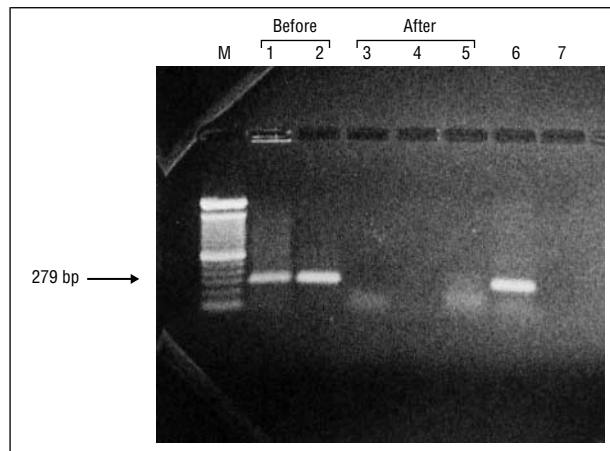

Figure 1. Detection of a *Bartonella henselae*-specific DNA target in DNA isolated from the blood and cerebrospinal fluid (CSF) of naturally infected individuals (case reports) before and after antimicrobial therapy. A specific primer pair was derived from the *B henselae* 16S ribosomal RNA gene fragment. The arrow indicates a *B henselae*-specific polymerase chain reaction (PCR) product of 279 base pairs (bp). Aliquots of DNA isolated from blood (lanes 1 and 3) and CSF (lanes 2 and 4 to 5) were subjected to *B henselae* amplification before and after antimicrobial therapy (lanes 1 and 2 and 3 to 5, respectively). Lane M contains a 100-bp ladder DNA marker. The positive control (lane 6) contains an American Type Culture Collection *B henselae*-positive control. The negative control (lane 7) contains a control for the PCR.

However, his arthralgia persisted throughout his therapy. A second lumbar puncture was done after 28 days of cefotaxime treatment. The 16S ribosomal RNA of *B henselae* was successfully amplified from DNA isolated from peripheral blood lymphocytes and CSF (**Figure 1**, lanes 1 and 2, respectively). Twenty-eight days after antimicrobial therapy, *B henselae* DNA was not detected in the blood and CSF of this patient (Figure 1, lanes 3 and 4 to 5, respectively). To increase the sensitivity of our PCR, the amount of input DNA isolated from the CSF was doubled. *Bartonella henselae* DNA was not detected after therapy (Figure 1, lane 5). In addition, *B burgdorferi* DNA was no longer detected (data not shown).

CASE 3

The third patient was a 15-year-old female adolescent with a history of Lyme disease treated with an 8-week course of doxycycline hyclate (200 mg/d). Following this therapy, the patient developed a gradual recurrence of symptoms over a 3-month period. She described arthralgia primarily affecting the hips, knees, and ankle joints. These symptoms were accompanied by fatigue, night sweats, headache, photophobia, menstrual irregularity, depressed mood, dizziness, insomnia, and the inability to concentrate in school. She was previously an excellent student, but she was unable to attend school for a 2-month period owing to this symptom complex.

There was no history of cat exposure and no known history of tick bite. *Bartonella henselae* serologic testing was done, and the results revealed the presence of *B henselae*-specific antibodies (IgG titer, 1:64 using IFA). Neuroborreliosis was suspected, and a lumbar puncture was performed. Results of CSF analysis revealed the presence of both *B burgdorferi*- (**Figure 2**, lane 1, before antimicrobial therapy) and *B henselae*-specific DNA (PCR

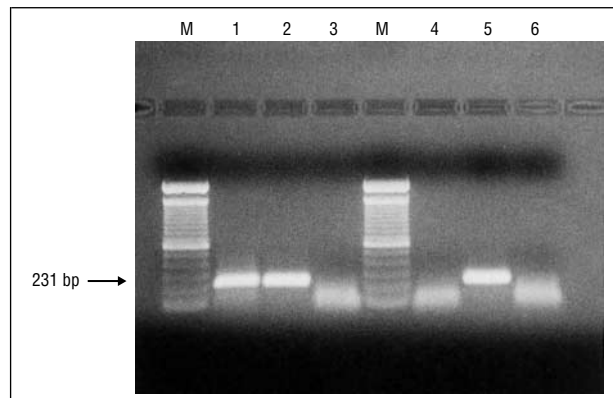

Figure 2. Detection of a *Borrelia burgdorferi*-specific DNA target from DNA isolated from the cerebrospinal fluid (CSF) of patient 3 before (lane 1) and after (lane 4) antimicrobial therapy. The arrow indicates a *B burgdorferi*-specific polymerase chain reaction (PCR) product of 231 base pairs (bp). Aliquots of DNA isolated from CSF before and after antimicrobial therapy (lane 1 and lane 4, respectively) were subjected to *B burgdorferi* amplification. Both M lanes contain a 100-bp ladder DNA marker. The positive controls (lanes 2 and 5) contain an American Type Culture Collection *B burgdorferi*-positive control. The negative controls (lanes 3 and 6) contain all the PCR components without DNA.

method). Treatment was initiated with a 28-day course of intravenous ceftriaxone sodium (2 g/d). The patient experienced symptomatic improvement by the end of the ceftriaxone regimen, and a second lumbar puncture was done. *Borrelia burgdorferi*-specific DNA was no longer detectable (Figure 2, lane 4, after antimicrobial therapy); however, *B henselae*-specific DNA persisted. It should be mentioned that this lumbar puncture was atraumatic (0 red blood cells per high-power field).

At this point, treatment was changed to intravenous doxycycline hyclate (100 mg every 12 hours). Most of her previously mentioned symptoms returned within 3 days of starting doxycycline therapy, including confusion and the inability to concentrate. Antibiotic therapy was changed to intravenous azithromycin (500 mg/d for 14 days). Her symptoms resolved promptly under azithromycin treatment. Specifically, her ability to read and perform mathematical tasks improved greatly. She reported improvement in memory, more restful sleep, and no further headache.

CASE 4

Our fourth study subject was a 30-year-old woman who became ill within a week after the removal of 2 ticks from her skin. She complained of fever, frontal headache, dizziness, fatigue, and upper extremity arthralgia. She noticed several small ticks on her pet cat, and these were subsequently identified as *I scapularis*. These ticks were positive for *B henselae*-specific DNA and negative for *B burgdorferi*-specific DNA. Her headaches and dizziness intensified, and computed tomographic images of the brain were taken, which revealed no distinct brain abnormality. Nonetheless, her neurologic symptoms persisted. *Bartonella henselae* was found on serologic testing (IgG titer, 1:256 using IFA). *Bartonella henselae*-specific DNA was amplified from her blood.

This patient exhibited no laboratory evidence of babesiosis, ehrlichiosis, or Lyme disease by PCR or West-

Table 2. Summary of Pretreatment Laboratory Data and Symptoms*

Patient No.	<i>Bartonella henselae</i> Antibody IgG	<i>B henselae</i> PCR Blood	<i>B henselae</i> PCR CSF	Lyme PCR CSF	Lyme Western Blot	Fatigue	Headache	Cognitive Dysfunction
1	+	+	+	+	Borderline	+	+	+
2	+	+	+	+	+	+	+	+
3	+	-	+	+	-	+	+	+
4	+	+	-	-	-	+	+	+

*PCR indicates polymerase chain reaction; CSF, cerebrospinal fluid; plus sign, positive findings; and minus sign, negative findings.

Table 3. Summary of Posttreatment Laboratory Data and Symptoms*

Patient No.	<i>Bartonella henselae</i> PCR Blood	<i>B henselae</i> PCR CSF	Lyme PCR CSF	Fatigue	Headache	Cognitive Dysfunction
1	-	-	-	-
2	-	-	-	-	-	-
3	-	+	-	+	-	+

*PCR indicates polymerase chain reaction; CSF, cerebrospinal fluid; plus sign, positive findings; minus sign, negative findings; and ellipses, not applicable.

ern blot analysis. Lumbar puncture was performed, and findings of CSF analysis were negative for *B burgdorferi*- and *B henselae*-specific DNA. She was treated with a 28-day course of oral doxycycline hyclate (300 mg/d), and her symptoms resolved during that period.

In summary, the common symptoms before therapy for all 4 patients were cognitive dysfunction, headache, and fatigue. All of our study subjects had a clinical presentation consistent with mild encephalopathy (**Table 2**). After antimicrobial therapy, our study subjects exhibited improved cognitive function, resolution of headaches, and a marked improvement in energy levels (**Table 3**).

COMMENT

Both *B henselae* and *B burgdorferi* have a well-established ability to infect the central nervous system, with a variety of resultant neurologic consequences. Cases of encephalopathy due to *B henselae* infection have been well described.¹⁶⁻¹⁸ Patients typically complain of persistent generalized headache and restlessness and may present with combative behavior.¹⁹ Nearly half of these patients with encephalopathy can develop seizures that may range from focal to generalized, and from brief and self-limited to status epilepticus. *Bartonella henselae*-induced encephalopathy may be a relatively frequent cause of status epilepticus in school-aged children.²⁰ The ability of this pathogen to cause persistent dementia following encephalitis has been demonstrated.²¹ Neuroophthalmic effects, including loss of vision, have been well documented.²²⁻²⁵

Cat-scratch disease is the most commonly recognized manifestation of human infection with *B henselae*. Interestingly, none of our study subjects displayed the clinical characteristics of cat-scratch disease. There have been no previously reported cases of tick-borne *B henselae* infection in humans. Vector competency has not been clearly established for tick species, and knowledge related to vector transmission

of *Bartonella* organisms is very incomplete.⁵ Vector-mediated transmission of *B henselae* to cats via fleas has been demonstrated.²⁶ Three of our study subjects had no prior exposure to cats. Our fourth patient removed several small ticks from her cat, and these tested positive for *B henselae* using PCR. This case was included in our study to illustrate that *B henselae* infection could be acquired as a tick-borne disease independent of *B burgdorferi* infection. One of our patients found a live deer tick in his household that tested positive on PCR analysis for both *B henselae* and *B burgdorferi*. These findings implicate the deer tick as a potential carrier of *B henselae*.

Three of our patients had a history of chronic Lyme disease with persistent symptoms despite previous attempts at antibiotic therapy. The concurrent finding of *B henselae*- and *B burgdorferi*-specific DNA in their CSF probably explains their prior lack of response to antibiotic therapy directed exclusively at Lyme disease. There were 8 CSF samples obtained from other patients during the same period that were negative for both *B burgdorferi* and *B henselae* using PCR analysis. Our third patient had persistently detectable *B henselae*-specific DNA in spinal fluid after a 28-day course of ceftriaxone therapy. Our second patient demonstrated the absence of both *B henselae*- and *B burgdorferi*-specific DNA after a 28-day course of cefotaxime treatment. Interestingly, *B henselae* has been shown to have in vitro susceptibility to cefotaxime (minimal inhibitory concentration [MIC90] of 0.25 µg/mL).²⁷ One of our patients exhibited prompt resolution of symptoms with a trial of azithromycin. A prospective, randomized, double-blind, placebo-controlled study has demonstrated azithromycin's efficacy against *B henselae*.²⁸ The report by Bass et al²⁸ has been the only study of its kind describing the efficacy of azithromycin against *B henselae*.

All of our patients were tested for other tick-borne diseases (*Babesia* and *Ehrlichia*). The results were nega-

tive on PCR analysis (data not shown). All of our patients exhibited varying levels of *B henselae*-specific antibodies on IFA. However, in a significant number of cases, the diagnosis cannot be made on the basis of IFA antibody testing alone.²⁹ Serologic testing was performed, including for IgM, and the IgM results were negative in these 4 cases. The limitations of serologic testing for *B henselae* have been described.³⁰ The sensitivity of culture for this organism is low when compared with PCR-based detection methods.³¹ Polymerase chain reaction detection of *B henselae* is especially useful in cases with a broad differential diagnosis^{32,33} and PCR played a pivotal diagnostic role in our study.

Despite antibiotic treatment, some patients with Lyme disease persistently exhibit symptoms associated with chronic Lyme disease syndrome or post-Lyme syndrome. These symptoms include neurocognitive impairment, persistent arthralgia, fatigue, and subjective memory loss.³⁴ The persistent symptomatology might be attributed to several factors. First, coinfections: in addition to transmitting *B burgdorferi*, a tick may harbor other pathogens, including *Babesia*, *Ehrlichia*, and *Bartonella* species.⁹ These multiple pathogens may survive Lyme antimicrobial therapy and be responsible for the persistent symptoms in individuals with post-Lyme syndrome. The importance of considering these coinfecting agents in the differential diagnosis cannot be overstated. Second, genetic predisposition might play a role in chronicity, pathogenesis, antimicrobial resistance, and prognosis for patients with Lyme disease.

There have been no previously reported cases of concurrent Lyme disease and *B henselae* infection. The zoonotic potential for human infection with *Bartonella* species has recently been well described.⁵ High levels of bacteremia are currently being documented in numerous domestic and wild animal species.⁵ Our data implicate *B henselae* as yet another tick-borne pathogen. Further vector competency studies are needed. The fact that our cases of concomitant central nervous system infection with *B henselae* and *B burgdorferi* were diagnosed in a 1-month period suggests that these coinfections may occur relatively frequently.

Acquisition of simultaneous coinfection of *B burgdorferi* and *Ehrlichia* or *Babesia* by *I scapularis* ticks is well documented.³⁵⁻³⁸ It was shown that the presence of either *B burgdorferi* or human granulocytic ehrlichiosis (HGE) in *I scapularis* ticks did not affect acquisition of the other agents from an infected host. In addition, transmission of the agents of Lyme disease and HGE by individual ticks was equally efficient and independent. Immunoserologic evidence of coinfection with *B burgdorferi*, *Babesia*, and HGE among individuals in tick-endemic areas is well documented. In one study it was reported that of 96 patients with Lyme borreliosis, 9 (9.4%) demonstrated immunoserologic evidence of coinfection.³⁸

The results presented herein provide evidence for coinfection, perhaps explaining the variable manifestations and clinical responses noted in some patients with tick-borne diseases. In certain clinical settings, laboratory testing for coinfection is of great value to ensure that appropriate antimicrobial treatment is given. Clinicians

continue to be challenged to explain the pathophysiology behind chronic Lyme disease. Persistent symptoms following even aggressive therapy for Lyme disease continue to frustrate both patients and their physicians. We put forth concurrent *B henselae* infection as one reason for ongoing symptoms in chronic Lyme disease. We consider this an introductory study and look forward to a more comprehensive evaluation of the role *B henselae* plays as a coinfecting agent in chronic Lyme disease. However, we are convinced that concomitant *B henselae* infection should be considered in neuroborreliosis cases refractory to standard therapy.

Accepted for publication May 24, 2001.

Corresponding author and reprints: Eli Mordechai, PhD, Medical Diagnostic Laboratories LLC, 133 Gaither Dr, Suite C, Mt Laurel, NJ 08054 (e-mail: emordechai@aol.com).

REFERENCES

- Bell WE. Parasitic infections of the brain. In: Rudolph A, Hoffman J, Rudolph C, eds. *Rudolph's Pediatrics*. 19th ed. Norwalk, Conn: Appleton & Lange; 1991:29,20.7.
- Kaplan RF, Jones-Woodward L. Lyme encephalopathy: a neuropsychological perspective. *Semin Neurol*. 1997;17:31-37.
- Treb J, Fernandez A, Haass A, Graner MT, Holzer G, Woessner R. Clinical and serologic follow-up in patients with neuroborreliosis. *Neurology*. 1998;51:1489-1491.
- Wong MT, Dolan MJ, Lattuada CP, et al. Neuroretinitis, aseptic meningitis, and lymphadenitis associated with *Bartonella (Rochalimaea) henselae* infection in immunocompetent patients and patients infected with human immunodeficiency virus type 1. *Clin Infect Dis*. 1995;21:352-360.
- Breitschwerd EB, Kordick DL. *Bartonella* infection in animals: carriership, reservoir potential, pathogenicity, and zoonotic potential for human infection. *Clin Microbiol Rev*. 2000;13:428-438.
- National Institute of Allergy and Infectious Diseases. *Research on Chronic Lyme Disease*. Bethesda, Md: National Institute of Allergy and Infectious Diseases; May 1997. NIAID Fact Sheet 1-3.
- Schouls LM, Van De Pol I, Rijpkema SG, Schot CS. Detection and identification of *Ehrlichia*, *Borrelia burgdorferi sensu lato*, and *Bartonella* species in Dutch *Ixodes ricinus* ticks. *J Clin Microbiol*. 1999;37:2215-2222.
- Kruszewska D, Tylewska-Wierbanowska S. Unknown species of *Rickettsiae* isolated from the *Ixodes ricinus* tick in Walcz. *Rocz Aked Med Bialymst*. 1996;41:129-135.
- Hofmeister EK, Kolbert CP, Abdulkarim AS, et al. Co-segregation of a novel *Bartonella* species with *Borrelia burgdorferi* and *Babesia microti* in *Peromyscus leucopus*. *J Infect Dis*. 1998;177:409-416.
- Persing DH, Mathiesen D, Marshall WF, et al. Detection of *Babesia microti* by polymerase chain reaction. *J Clin Microbiol*. 1992;30:2097-2103.
- Relman DA, Loutit JS, Schmidt TM, Falkow S, Tompkins LS. The agent of bacillary angiomatosis. *N Engl J Med*. 1990;323:1573-1580.
- Cogswell FB, Banter CE, Hughes TG, et al. Host DNA can interfere with detection of *Borrelia burgdorferi* in skin biopsy specimens by PCR. *J Clin Microbiol*. 1996;34:980-982.
- Chu FK. Rapid and sensitive PCR-based detection and differentiation of aetiological agents of human granulocytotropic and monotropic ehrlichiosis. *Mol Cell Probes*. 1998;12:93-99.
- Schmidt BL. PCR in laboratory diagnosis of human *Borrelia burgdorferi*. *Clin Microbiol Rev*. 1997;10:185-201.
- Pieper RO, Futscher BW, Dong Q, Ellis TM, Erickson LC. Comparison of 0-6 methylguanine DNA methyltransferase (MGMT) mRNA levels in Mer-human tumor cell lines containing the MGMT gene by the polymerase chain reaction technique. *Cancer Commun*. 1990;2:13-20.
- Wheeler SW, Wolf SM, Steinberg EA. Cat-scratch encephalopathy [comments]. *Neurology*. 1997;49:876-878.
- Silver BE, Bean CS. Cat-scratch encephalopathy. *Del Med J*. 1991;63:365-368.
- Yagupsky P, Sofer S. Cat-scratch encephalopathy presenting as status epilepticus and lymphadenitis. *Pediatr Emerg Care*. 1990;6:43-45.
- Harvey RA, Misselbeck WJ, Uphold RE. Cat-scratch disease: an unusual cause of combative behavior. *Am J Emerg Med*. 1991;9:52-53.

20. Armengol CE, Hendley JD. Cat-scratch disease encephalopathy: a cause of status epilepticus in school-aged children. *J Pediatr*. 1999;134:635-638.
21. Revol A, Vighetto A, Jonvet A, Aimard G, Trillet M. Encephalitis in cat-scratch disease with persistent dementia. *J Neurol Neurosurg Psychiatry*. 1999;55:133-135.
22. Chrousos GA, Drak AV, Young M, Kattah J, Sirdofsky M. Neuroretinitis in cat-scratch disease. *J Clin Neuroophthalmol*. 1990;10:92-94.
23. Gray AV, Reed JB, Wendel RT, Marse LS. *Bartonella henselae* infection associated with peripapillary angioma, branch retinal artery occlusion, and severe vision loss. *Am J Ophthalmol*. 1999;127:223-224.
24. Golnik KC, Marotto ME, Fanons MM, et al. Ophthalmic manifestations of *Rochalimaea* species [comments]. *Am J Ophthalmol*. 1994;118:145-151.
25. Reed JB, Scales DK, Wong MT, Cattuada CP Jr, Dolan MJ, Schwab IR. *Bartonella henselae* neuroretinitis in cat-scratch disease: diagnosis, management, and sequelae [comments]. *Ophthalmology*. 1998;105:459-466.
26. Chomel BB, Kasten RW, Floyd-Hawkins K, et al. Experimental transmission of *Bartonella henselae* by the cat flea. *J Clin Microbiol* 1996;34:1952-1956.
27. Maurin M, Gasquet S, Ducco C, Raoult D. MICs of 28 antibiotic compounds for 14 *Bartonella* (formerly *Rochalimaea*) isolates. *Antimicrob Agents Chemother*. 1995;39:2387-2391.
28. Bass JW, Freitas BC, Freitas AD, et al. Prospective randomized double-blind placebo-controlled evaluation of azithromycin for treatment of cat-scratch disease. *Pediatr Infect Dis J*. 1998;17:447-452.
29. Flexman JP, Chen SC, Dickeson DJ, Pearman JW, Gilbert GL. Detection of antibodies to *Bartonella henselae* in clinically diagnosed cat-scratch disease. *Med J Aust*. 1997;166:532-535.
30. Bergmans AM, Peters MF, Schellekens JF, et al. Pitfalls and fallacies of cat-scratch disease serology: evaluation of *Bartonella henselae*-based indirect fluorescence assay and enzyme-linked immunoassay. *J Clin Microbiol*. 1997;35:1931-1937.
31. LaScola B, Raoult D. Culture of *Bartonella quintana* and *Bartonella henselae* from human samples: a 5-year experience (1993 to 1998). *J Clin Microbiol*. 1999;37:1889-1905.
32. Gottlieb T, Atkins BL, Robson JM. Cat-scratch disease diagnosed by polymerase chain reaction in a patient with suspected tuberculous lymphadenitis. *Med J Aust*. 1999;170:168-170.
33. George TI, Manley G, Koehler JE, Hung VS, McDermott M, Bollen A. Detection of *Bartonella henselae* by polymerase chain reaction in brain tissue of an immunocompromised patient with multiple enhancing lesions: case report and review of the literature. *J Neurosurg*. 1998;89:640-644.
34. Bujak DI, Weinstein A, Dornbush RL. Clinical and neurocognitive features of the post Lyme syndrome. *J Rheumatol*. 1996;23:1392-1397.
35. Levin ML, Fish D. Acquisition of coinfection and simultaneous transmission of *Borrelia burgdorferi* and *Ehrlichia phagocytophobia* by *Ixodes scapularis* ticks. *Infect Immun*. 2000;68:2183-2186.
36. Belongia EA, Reed KD, Mitchell PD, et al. Clinical and epidemiological features of early Lyme disease and human granulocytic ehrlichiosis in Wisconsin. *Clin Infect Dis*. 1999;29:1472-1477.
37. Magnarelli LA, Dumler JS, Anderson JF, et al. Coexistence of antibodies to tick-borne pathogens of babesiosis, ehrlichiosis, and Lyme borreliosis in human sera. *J Clin Microbiol*. 1995;33:3054-3057.
38. Mitchell PD, Reed KD, Hofkes JM. Immunoserologic evidence of coinfection with *Borrelia burgdorferi*, *Babesia microti*, and human granulocytic *Ehrlichia* species in residents of Wisconsin and Minnesota. *J Clin Microbiol*. 1996;34:724-727.